

NATIONAL VETERINARY LABORATORY

P.O. Box 239, 1Tice Road Franklin Lakes, NJ 07417 877-NVL-LABS (877-685-5227)

www.natvetlab.com

NEWSLETTER

Feline Bartonella Diseases: Pathogenesis and Description[©]

Evelyn E. Zuckerman, Editor

Summer 2003

Vol. 2, Number 3

In This Issue:

The summer 2003 issue of the NVL Newsletter will review the pathogenesis and the spectrum of feline *Bartonella* diseases.

Bartonella Pathogenesis

Feline *Bartonella* are Gram-negative bacilli that possess pili which are hair-like structures found on the bacteria's surface. *Bartonella* have a strong tendency to stick or clump together in tissues and in culture and to stick to, and penetrate, RBCs and endothelial cells. The ability to adhere to each other, and to the membranes of RBCs and endothelial cells, leads to the wide and varied tissue pathogenesis observed in cats, dogs and people. Pili and a protein called deformin are probably responsible for the sticky properties. ¹

The wide tissue tropism of Bartonella is due to the adhesion to endothelial cells which are the constituents of capillaries. Bartonella proteins stimulate endothelial cells (Figure 1) to proliferate causing neovascularization or angiogenesis. Thus, Bartonella induce chronic lymphocytic plasmacytic granulomatous inflammatory reactions in highly vascular tissues throughout the infected animal's body. These tissues are: oral and respiratory mucosa, ocular tissues, the gastrointestinal tissues, the skin, and organs such as the liver, spleen and lymph nodes. In fact, since capillaries are found in all tissues, all tissues are susceptible to the inflammatory effects of Bartonella. The tissue reactions are apparent to the cat owners and veterinarians in the mucosa of the mouth, eye and respiratory tract or evidenced in the GI tract by chronic vomiting or diarrhea.

Figure 1 Bartonella Inflammation

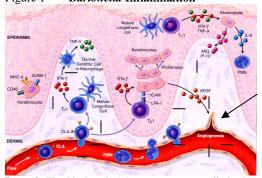

Legend: The black rods (--) represent *Bartonella* in the skin or mucosa. The bacteria induce angiogenesis (arrow) and an outpouring of inflammatory cytokines which recruit inflammatory cells such as lymphocytes, plasma cells and macrophages.

Feline Bartonella Diseases:

Feline *Bartonella* diseases are characterized by chronic inflammation of vascular tissues.²⁻¹⁶ Inflammatory reactions often occur concurrently in multiple sites such as the oral and respiratory tissues, ocular and oral tissues or in other combinations. Although numerous pathogenic organisms can cause inflammatory diseases in various tissues, it appears that *Bartonella* is the cause of about 50% of the following conditions:^{14,16}

Feline Bartonella Diseases:

Oral Disease:

Gingivitis

Stomatitis

Oral Ulcers

Submandibular lymphadenopathy

Respiratory Diseases:

URI

Rhinit is

Sinusitis

Ocular Disease:

Uveitis

Chorioretinitis

Conjunctivitis

Intestinal Diseases:

Inflammatory bowel disease

Diarrhea (chronic)

Vomiting (chronic)

Other Diseases:

Lymphadenopathy

Fever of unknown origin

Hepatic peliosis

Bacillary angiomatosis

Valvular heart disease (murmurs)

Experimentally induced feline diseases include: fever, lymphadenopathy, renal disease, neurological signs, anemia, reproductive failure, cardiac lesions and cholangitis. ^{6-8,12,13} We and others have described chronic inflammatory diseases associated with *Bartonella* infections in pet cats. ^{2,4,7,14,16} It should be noted that many of these diseases, identical to those seen in cats, were first found to be caused by feline *Bartonella* in humans.

Bartonella references can be obtained at: www.nlm.nih.gov/

The following are a group of photographs of *Bartonella* diseases of pet cats.

Proliferative gingivitis

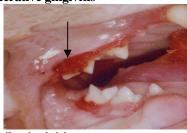

Juvenile gingivitis

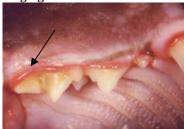

Oral ulcers

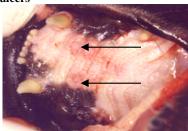

Upper respiratory disease- chronic

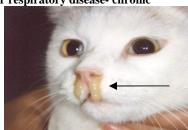

Rhinitis- chronic 1.5 years

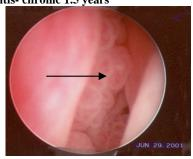

Uveitis, blepharitis and conjunctivitis

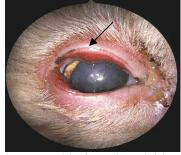

Chronic blepharitis & conjunctivitis

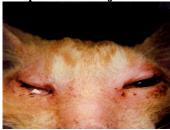

Chronic conjunctivitis

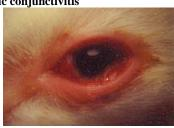

Lymphadenopathy

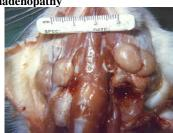

Skin nodule- acne (granuloma)

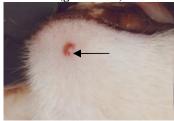

Skin nodules- granulomas in ear

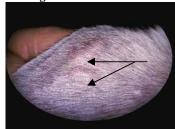

Diarrhea- chronic

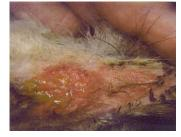

Therapy

Therapy of feline *Bartonella* diseases is relatively easy. We recommend oral azithromycin-10mg/kg once daily for 21 days. We have reported successful therapy results in approximately 80% of cats with *Bartonella* diseases. 5,15,17 Therapy failures may be explained by the possibility that the presence of *Bartonella*, in these cats, may represent only coincidental infections and may not be the cause of the clinical disease.

Therapy Results:

Gingivitis: Before

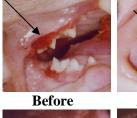

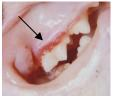

After

Respiratory Disease:

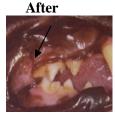

Before



Conjunctivitis:
Before



Skin Nodule: Before



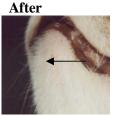

Uveitis & Conjunctivitis:

Before Af

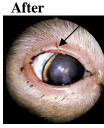

Case photographs courtesy of:

Jan Corbishley, B.S. Oradell Animal Hospital, Paramus, NJ: gingivitis, respiratory disease & skin nodule- chin.

Dr. Jack Broadhurst, Cat Health Clinic, Pinehurst, NC: Blepharitis & conjunctivitis and chronic diarrhea.

Dr. Kerry Ketring, All Animal Eye Clinic, Cincinnati, OH: uveitis & ear skin nodules.

Dr. Larry Kantrowitz, Oradell Animal Hospital, Paramus, NJ: rhinitis.

References:

- 1. Xu, YH, Lu, ZY & Ihler, GM. Purification of deformin, an extracellular protein synthesized by *Bartonella bacilliformis* which causes deformation of erythrocyte membranes. Biochim. Biophys. Acta. 1234: 173-83, 1995.
- 2. Childs, JE, et al.: Epidemiologic observations on infection with *Rochalimaea* (*Bartonella*) species among cats living in Baltimore, MD. J Am Vet Med Assoc 204:1775-1778, 1994.
- 3. Breitschwerdt, EB, and Kordick, DL: Bartonellosis. J Am Vet Med Assoc 206:1928-1931, 1995.
- 4. Hardy, W.D., Jr., Zuckerman, E.E., Gold, J.W.M., Baron, P., Kiehn, T.E., Polsky, B., and Armstrong, D. Immunogenic proteins of *Bartonella henselae* defined by western immunoblots with naturally infected cat sera. 95th General Meeting, American Society for Microbiology, Washington, D.C., May 21-25, 1995.
- 5. Hardy, W.D., JR., Zuckerman, E.E., Corbishley, J., Gold, J.W.M., Baron, P., Gilhuley, K., Kiehn, T.E., Polsky, B., and Armstrong, D. Successful therapy of *Bartonella henselae* bacteremic healthy pet cats. Annual Meeting, 1nfectious Disease Society of America, New Orleans, September, 1996
- 6. Kordick DL, Breitschwerdt EB: Relapsing bacteremia after blood transmission of *Bartonella henselae* to cats. Am J Vet Res 58:492-497, 1997.
- 7. Abbott RC, et al.: Experimental and natural infection with *Bartonella henselae* in domestic cats. Comp Immunol Microbiol Infect Dis 20:41-51, 1997.
- 8. Gurfield AN, et al.: Coinfection with *Bartonella clarridgeiae* and *Bartonella henselae* and with different *Bartonella henselae* strains in domestic cats. J Clin Microbiol 35:2120-2123, 1997.
- 9. Heller R et al.: Prevalence of *B. henselae* and *B. clarridgeiae* in stray cats. J Clin Microbiol 35:1327, 1997.
- 10. Foley JE, et al.: Seroprevalence of *Bartonella henselae* in cattery cats: association with cattery hygiene and flea infestation. Vet Q 20:1-5, 1998.
- 11. Lappin MR and Black JC: *Bartonella spp* infection as a possible cause of uveitis in a cat. J Am Vet Med Assoc 214: 1205-1207, 1999.
- 12. Kordick DL et al.: Clinical and pathologic evaluation of chronic *Bartonella henselae* or *Bartonella clarridgeiae* infection in cats. J Clin Microbiol 37:1536-1547, 1999.
- 13. Mikolajczyk MG, O'Reilly KL: Clinical disease in kittens inoculated with a pathogenic strain of *Bartonella henselae*. Am J Vet Res 61:375-379, 2000.
- 14. Hardy, WD, Jr., Zuckerman, E, Corbishley, J. Seroprevalence of *Bartonella*-infection in healthy and diseased cats in the United States and Caribbean: Evidence for *Bartonella*-induced diseases in cats. International Conference of the American Society for Rickettsiology, Big Sky, Montana, August 17-22, 2001.
- 15. Hardy, WD, Jr., Zuckerman, EE, Corbishley, J, Gold, JWM³, Baron, P, Polsky, B, Gilhuley, K, Kiehn, TE, and Armstrong, DA. Efficacy of high dose, long duration Doxycycline or Azithromycin treatment for *Bartonella* infections in pet cats. International Conference of the American Society for Rickettsiology, Big Sky, Montana, August 17-22, 2001.
- 16. Hardy, WD, Jr., Zuckerman, E., & Corbishley, J. Serological evidence that *Bartonella* cause gingivitis and stomatitis in cats. American Veterinary Dental Society Meeting, Savannah, GA, October 2002.
- 17. Hardy, WD, Jr., Corbishley, J., & Zuckerman, E.E. Azithromycin therapy of *Bartonella*-infected cats with gingivitis and stomatitis. American Veterinary Dental Society Meeting, Savannah, GA, October 2002.